

Blast-Induced Tinnitus & Its Treatment Strategies

Jinsheng Zhang, Ph.D.

Depts of Otolaryngology & Communication Sci & Disorders
Wayne State University

WAYNE STATE
UNIVERSITY
SCHOOL OF MEDICINE

Otolaryngology
Head and Neck Surgery



Blast-Induced Tinn & Related TBI

- 1) Blast-induced trauma is the “signature injury” from war theaters.
- 2) More soldiers survive bomb blasts due to improved armor & medicine. But blast often leaves soldiers with “invisible” mTBI.
- 3) Chronic tinnitus and hearing loss are the most frequent auditory-related co-morbidities.
- 4) Tinnitus along with post-traumatic stress can impact activities of daily living by producing:

Sleepless Nights,
Constant **Anxiety**,
Crazy **Mood Swings**,
Helpless **Depression**,
Energy Sapping **Exhaustion**,
Overall **Stress in Your Life.**

“The Ringing Just Won’t Stop!!!”



Secondary blast-induced neurotrauma
(penetrating head injury)



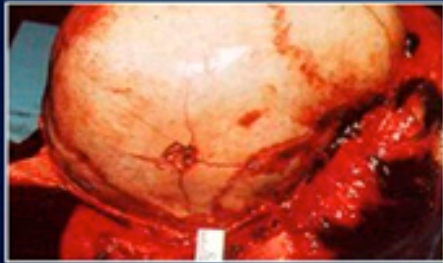

Primary blast-induced neurotrauma
(without a direct blow to the head)



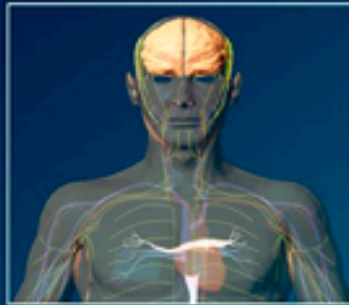

- kinetic energy transfer to the CNS
- lung injury- induced hypoxia/ischemia
- hemorrhage-induced hypoxia/ischemia
- hormones released from injured tissue

Tertiary blast mechanisms
(i.e. effect of the impacts
with other objects)



Site of impact
"coup"



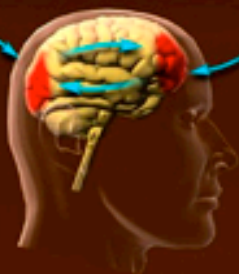

Injury to the brain
opposite the site
of impact
"contrecoup"

Secondary blast mechanisms
(i.e. effect of the missiles
being propelled by
blast force)

Primary blast mechanisms
(i.e. effects of the blast wave itself)

Tertiary blast-induced neurotrauma
(coup-contrecoup)

QUESTIONS & ISSUES

- 1) Noise exposure causes hyperactivity, hypersynchrony and plastic reorganization in auditory centers. **However, the mechanisms and loci subserving blast-induced tinnitus and related TBI are unclear.**
- 2) The development and persistence of tinnitus is compounded by brain mechanisms associated with HL, hyperacusis, and cognitive problems associated with anxiety, emotion and fear. **Need to address the associated cognitive status and psychological state.**

HYPOTHESES

- 1) Given that blast-related injuries cause damage to air- and fluid-filled sensory structures in the ear, the resulting degeneration of the AN triggers a cascade of anatomical, electrophysiological, and neurobiochemical plasticity in auditory pathways that could cause “tinnitus”.
- 2) Shock waves can yield direct shearing impact to the brain, which could also induce tinnitus through TBI-induced neuroplasticity.

Experimental Schedule

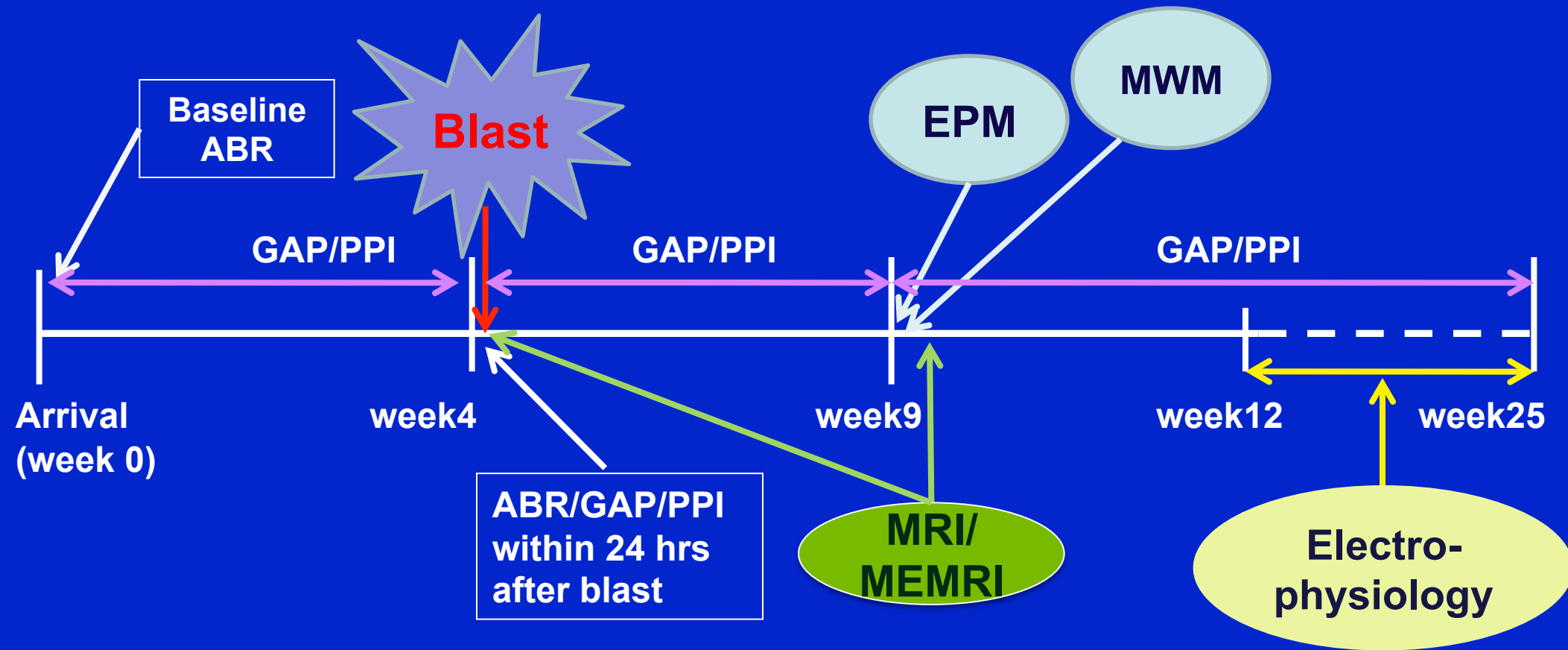

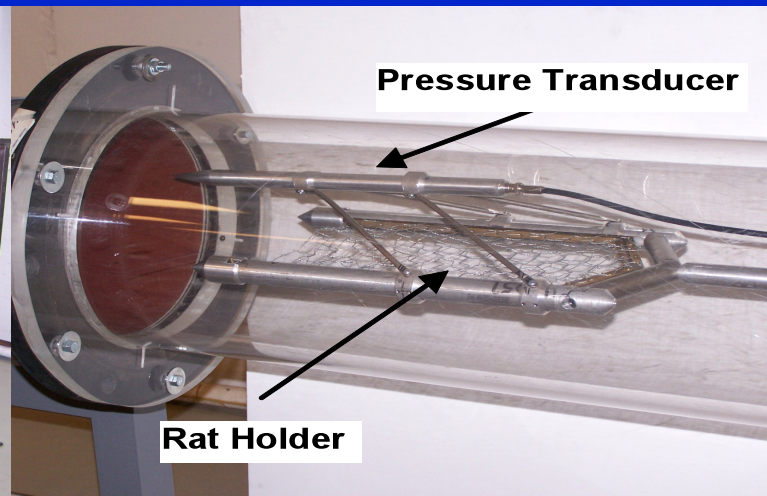

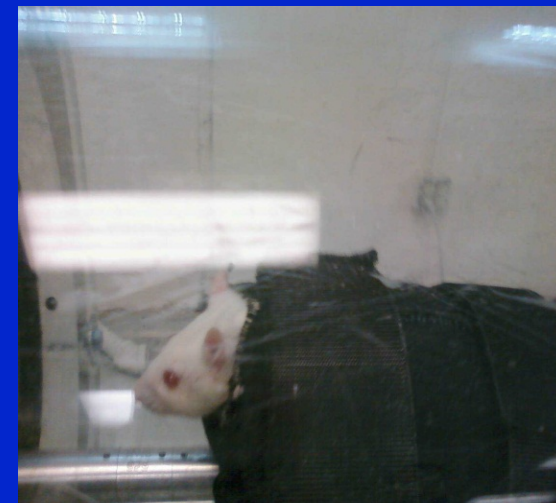

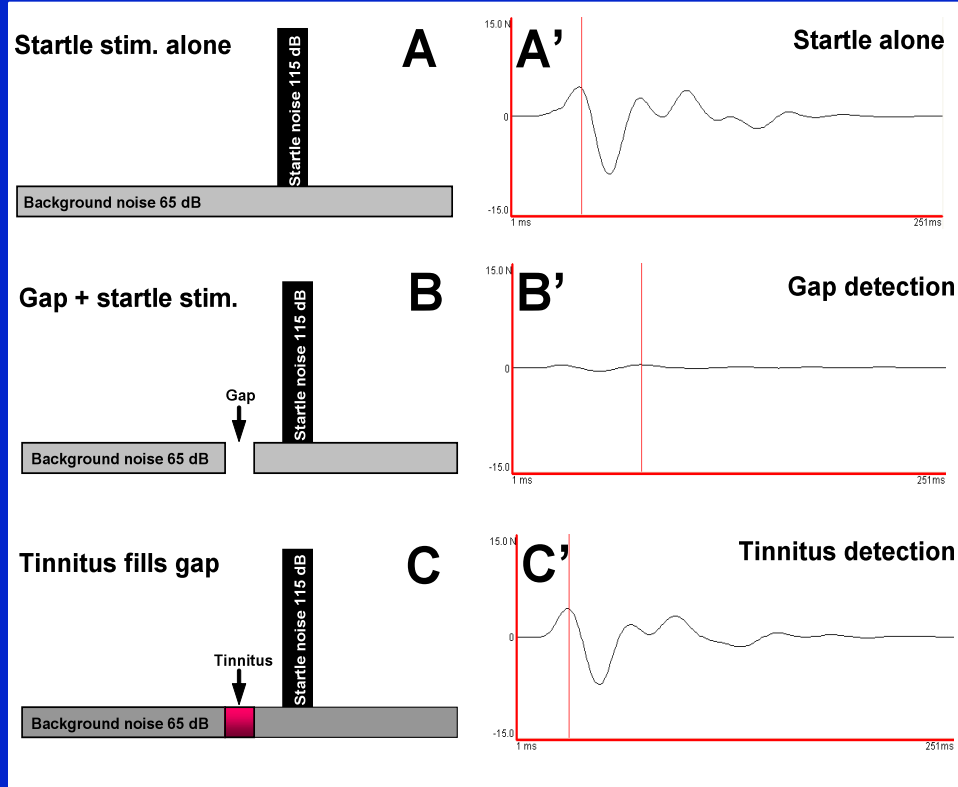

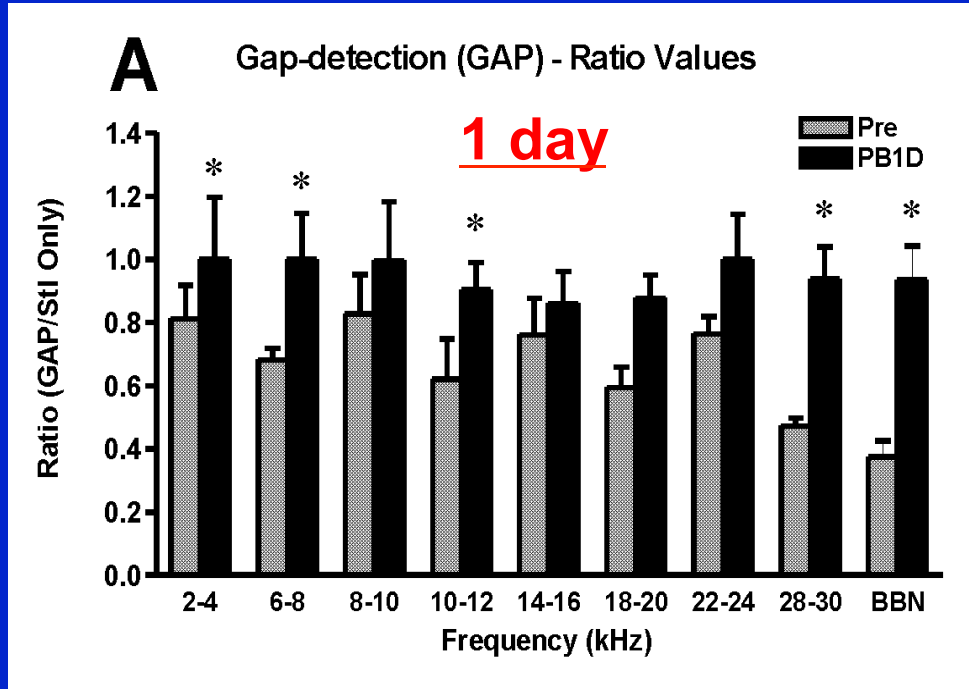

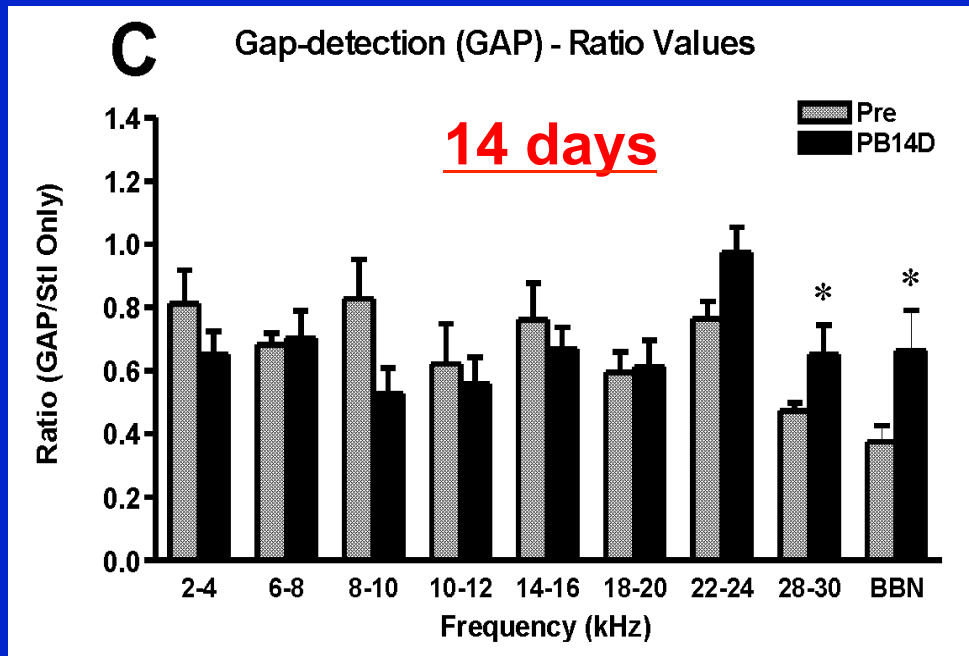

Tinnitus: 30, 90 days

Elevated Plus Maze - Anxiety

- Each animal was handled 5 days x 3 min/day prior to testing.
- Acclimated for 3 hours in the lab.
- 5 min in the maze
- Lighting:
 - 1.5 lux in open arm
 - 0.09 lux in closed arm

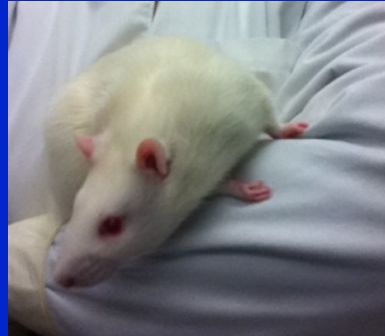

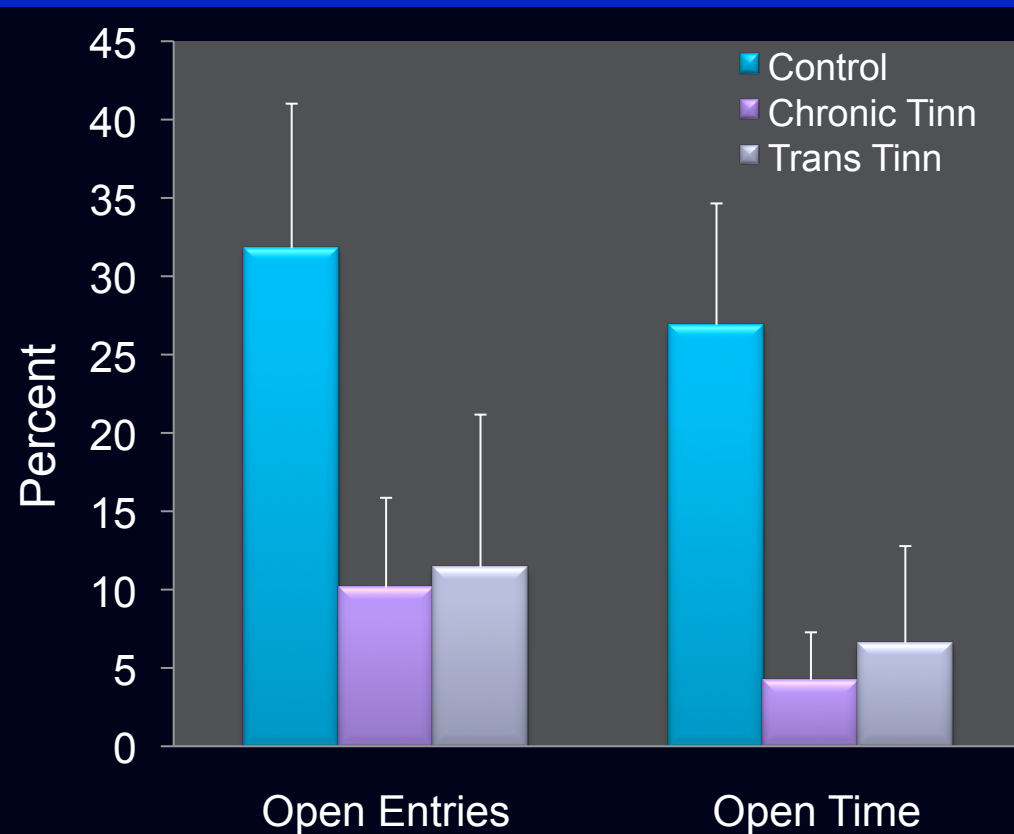

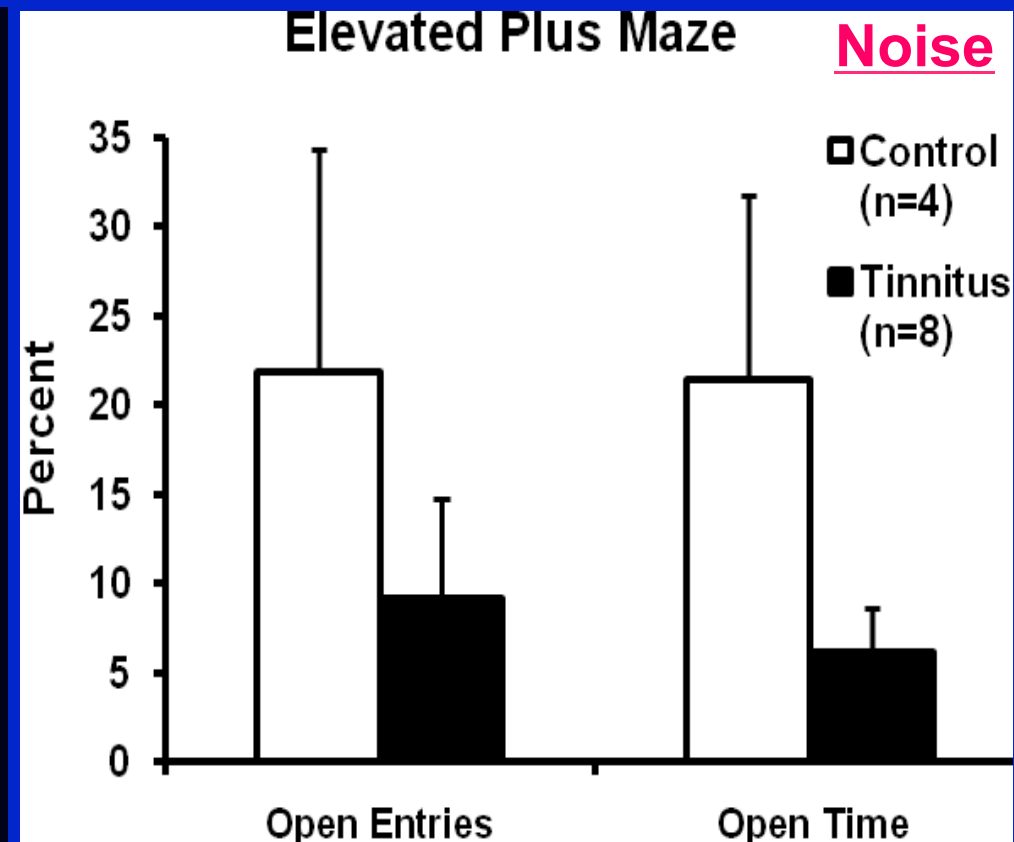

I. MRI Imaging

Post-Blast MRI-DTI

Mao et al., (J Neurotrauma, 2011)

Before

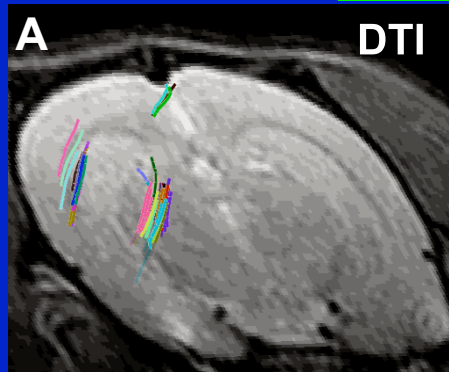

After



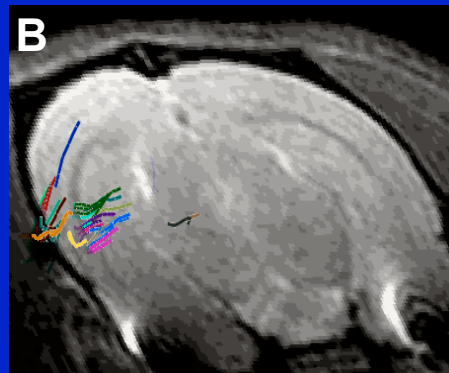

Axial Diffusivity

(n=7)



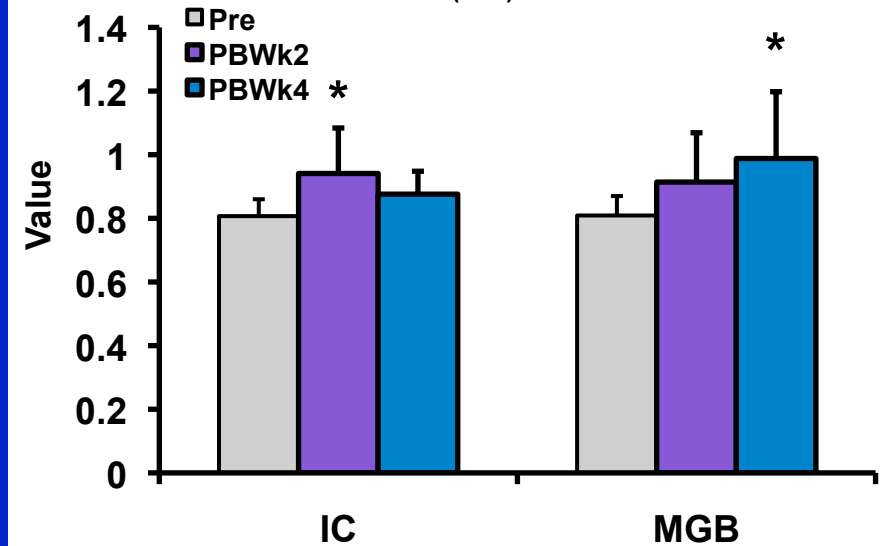

Fractional Anisotropy

(n=7)

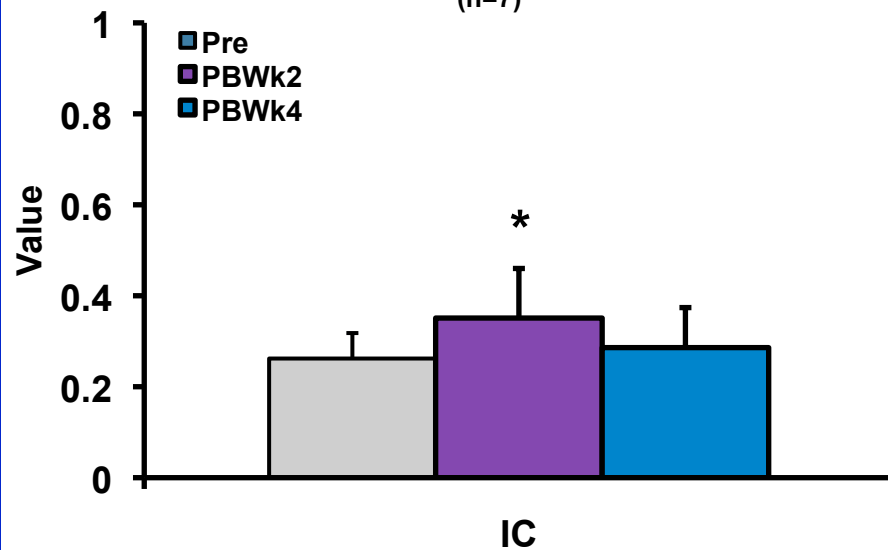

Apparent Diffusion Coefficient

(n=7)



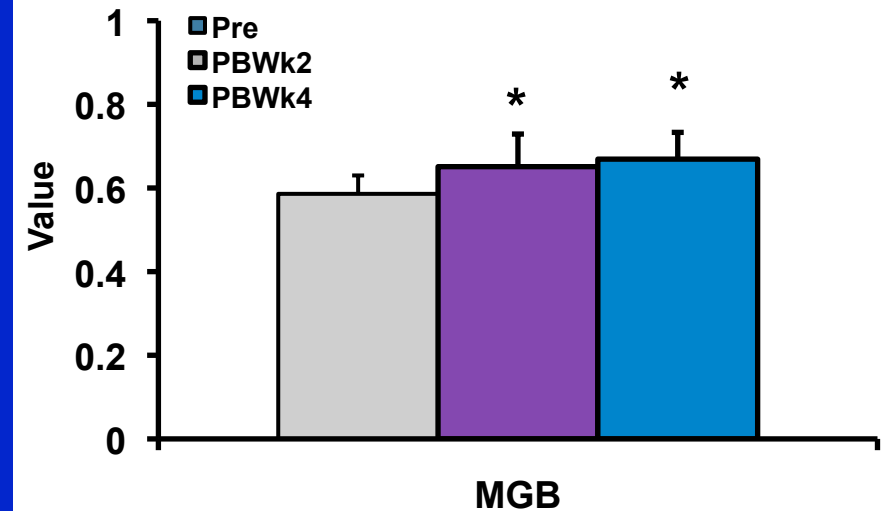

Post-blast MEMRI – Mn²⁺ accumulation



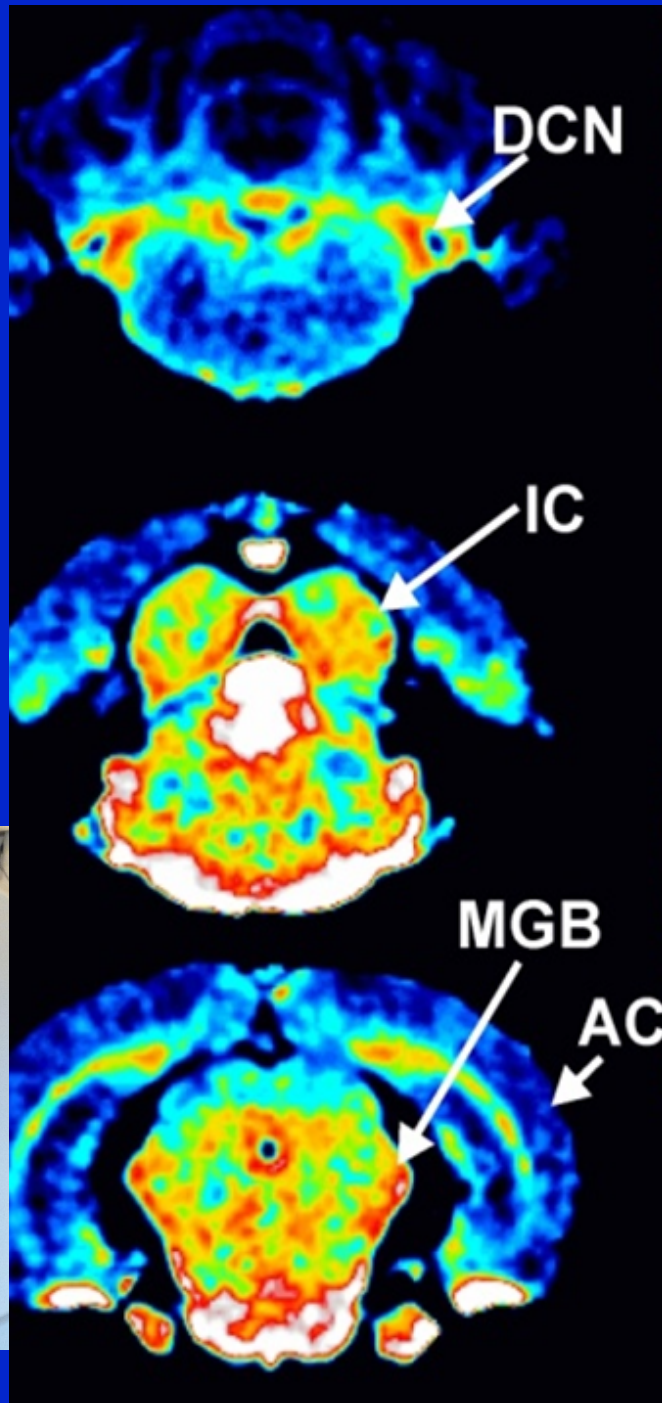

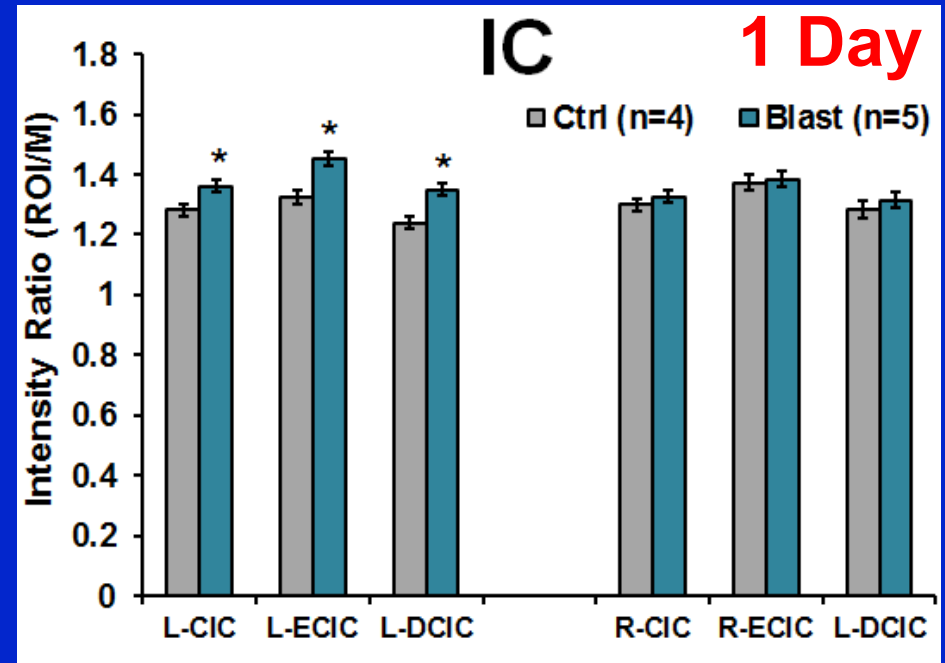

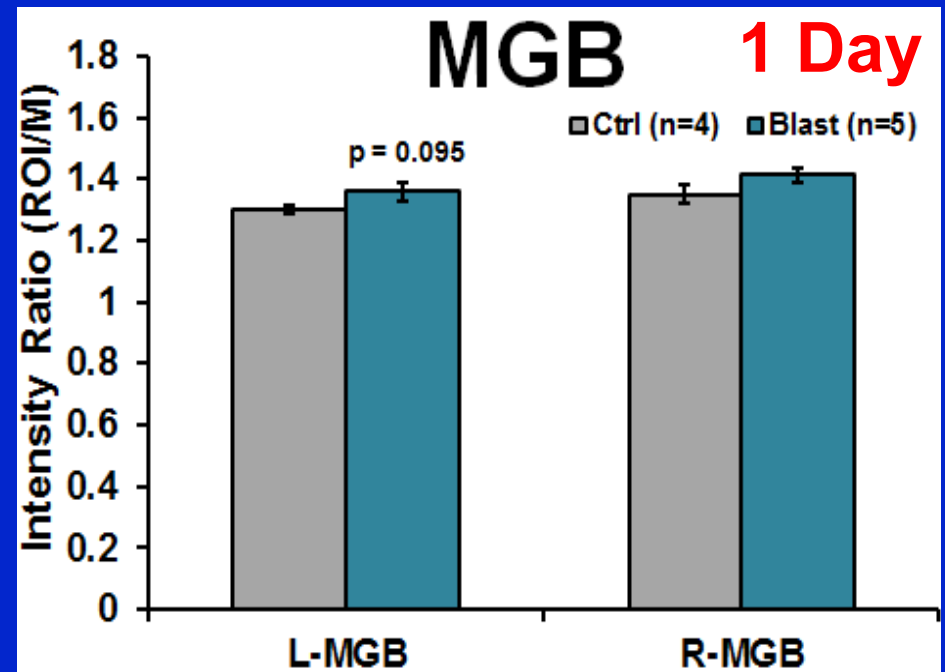

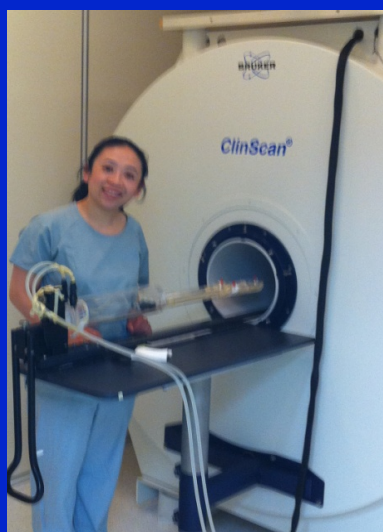

Jessica Ouyang

DISCUSSIONS & SUMMARY

- 1) Single blast exposure induced early-onset tinnitus at multiple frequencies, which converged towards high-Hz region over time. The induced tinnitus was accompanied by hearing impairment, enhanced anxiety, and mTBI.
- 2) Blast-induced DTI changes and Mn²⁺ increases in the IC and MGB at early times suggest that tinnitus may be subserved by plasticity in the auditory brainstem and thalamus.
- 3) Following injury, both degenerative and compensatory processes are involved, possibly resulting in the no apparent change in the CN. Mn²⁺ increases in the AC and changes in non-auditory centers take longer time to appear, involving in chronic tinnitus.

II. Electrophysiology

Neural correlates of tinnitus

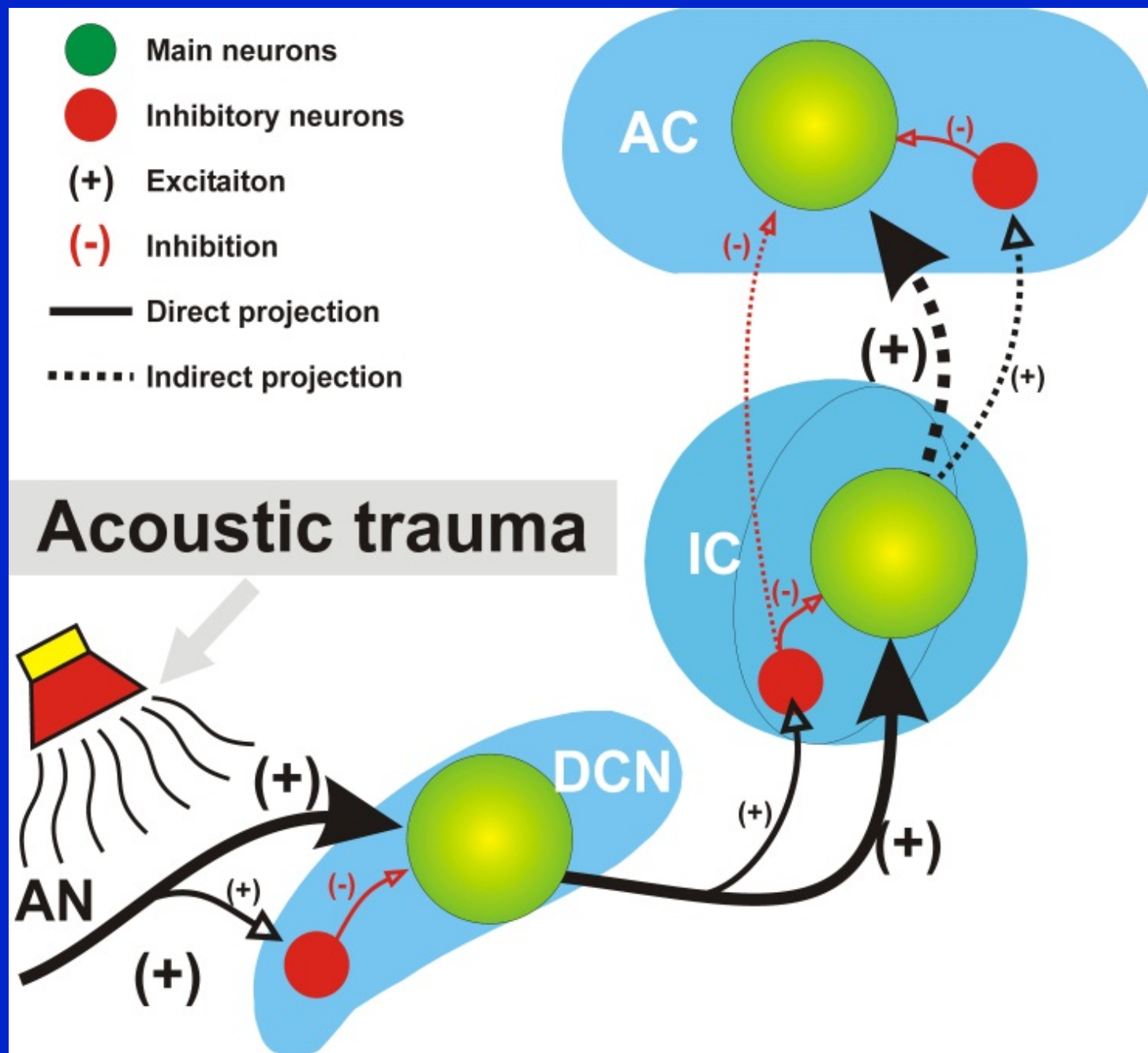

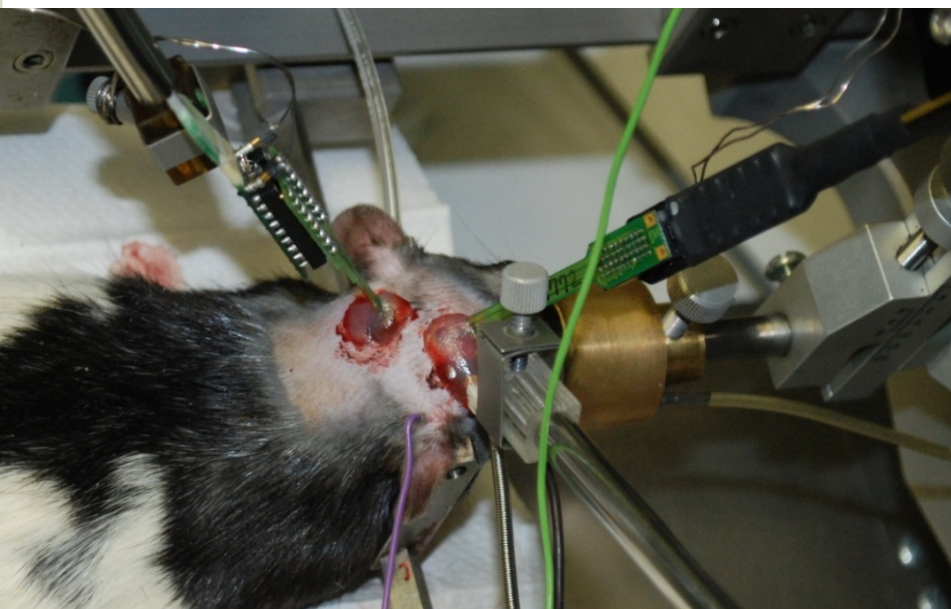

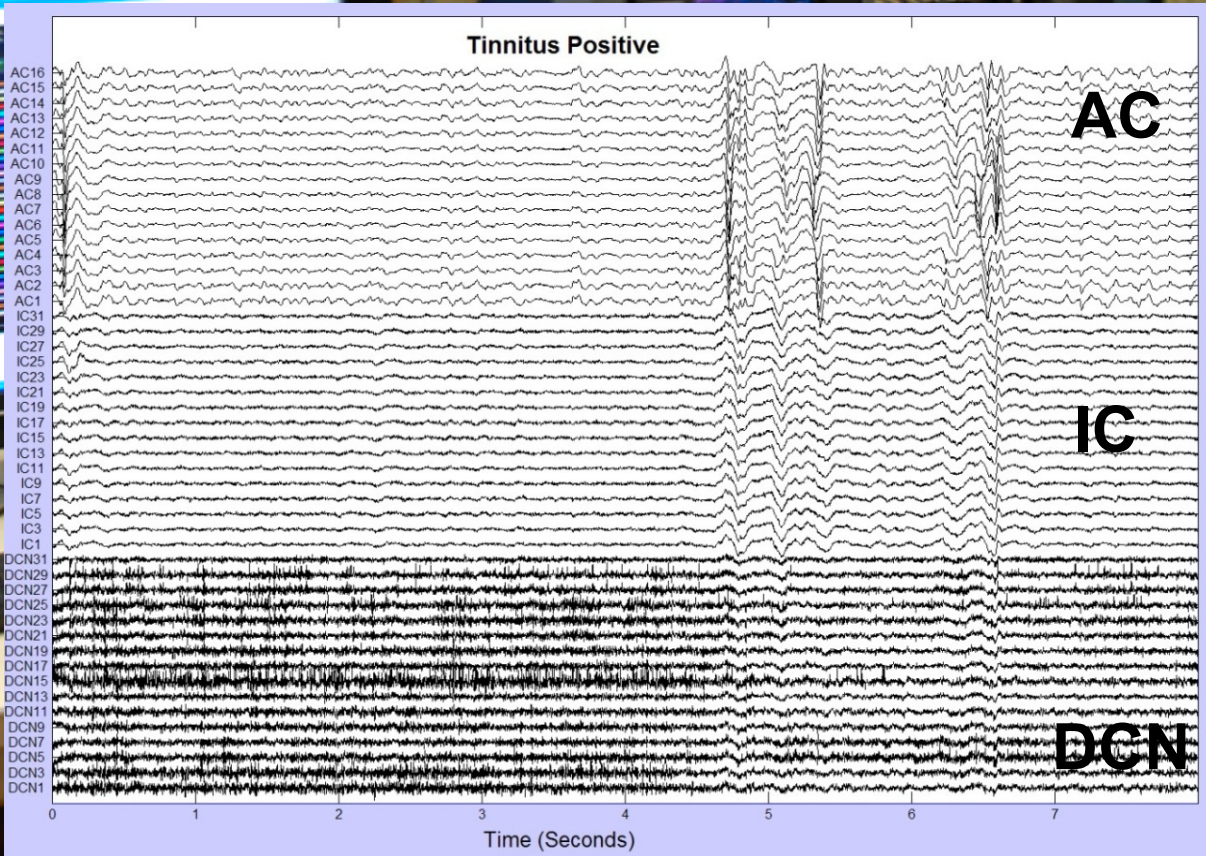

Post-Blast Electrophysiology

Coherence (30 days)

Tinni(-) γ band

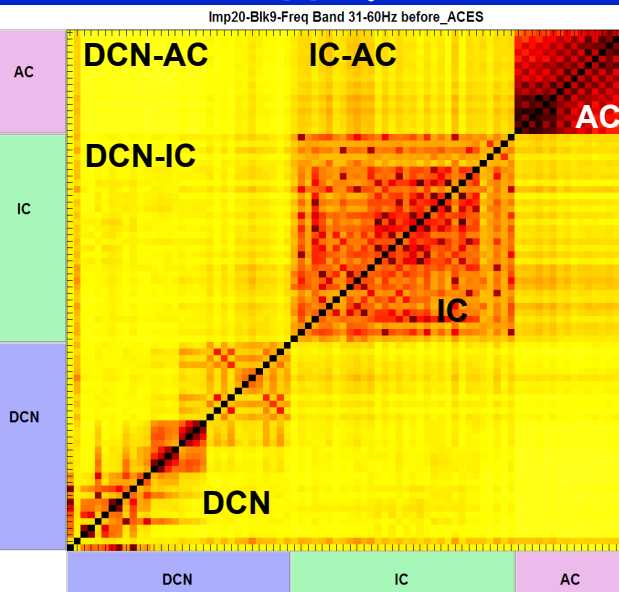

Tinni(+) γ band



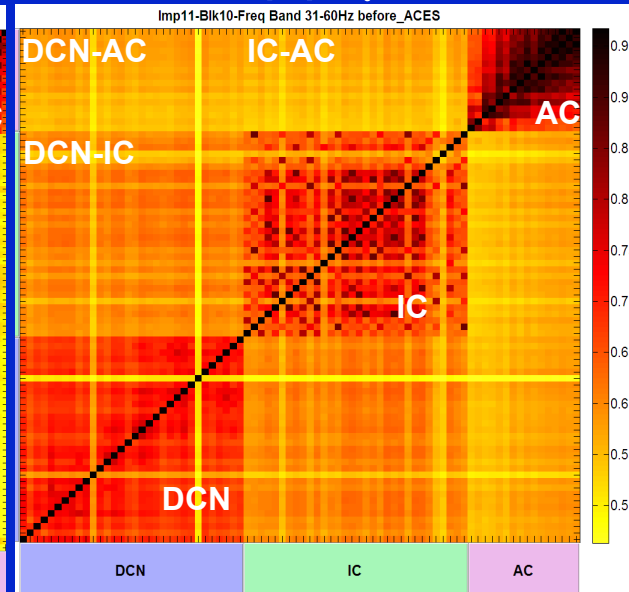

Net changes

(Tinnitus⁽⁺⁾ – Tinnitus⁽⁻⁾)



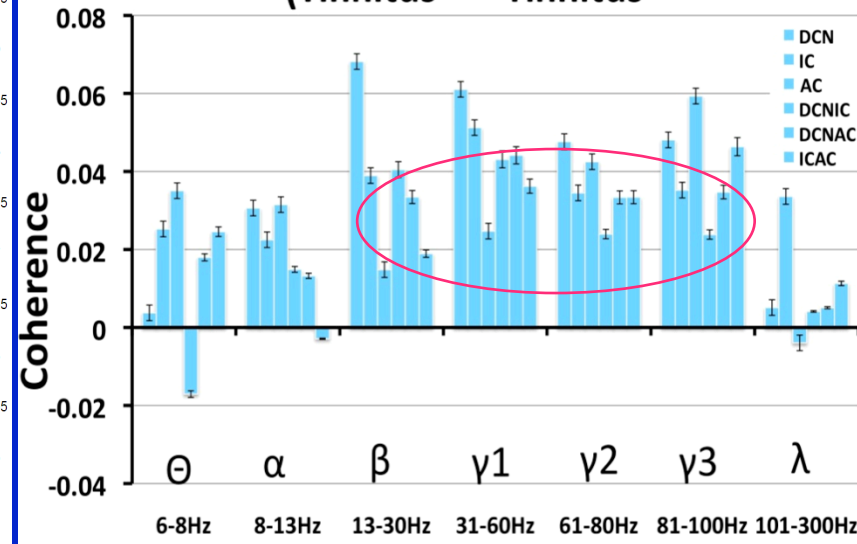

Increased coherence at broadband especially γ band activity within and among the DCN, IC and AC appears to be consistently associated with tinnitus.

III. Treatment Strategies

Treatment strategies for Tinnitus

Auditory



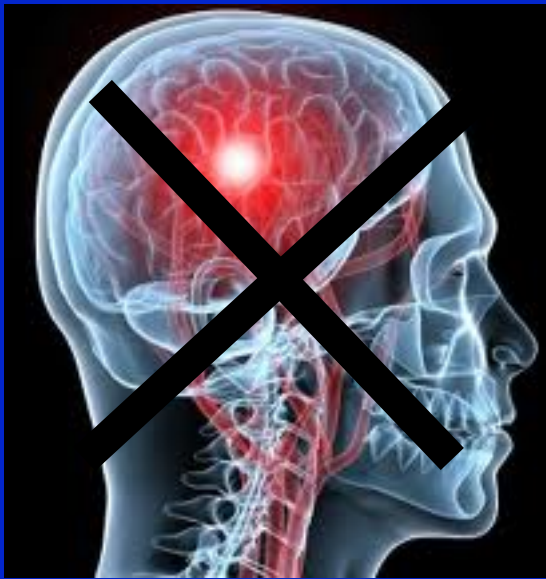

Link



Non-Auditory



Neuromodulation to suppress tinnitus

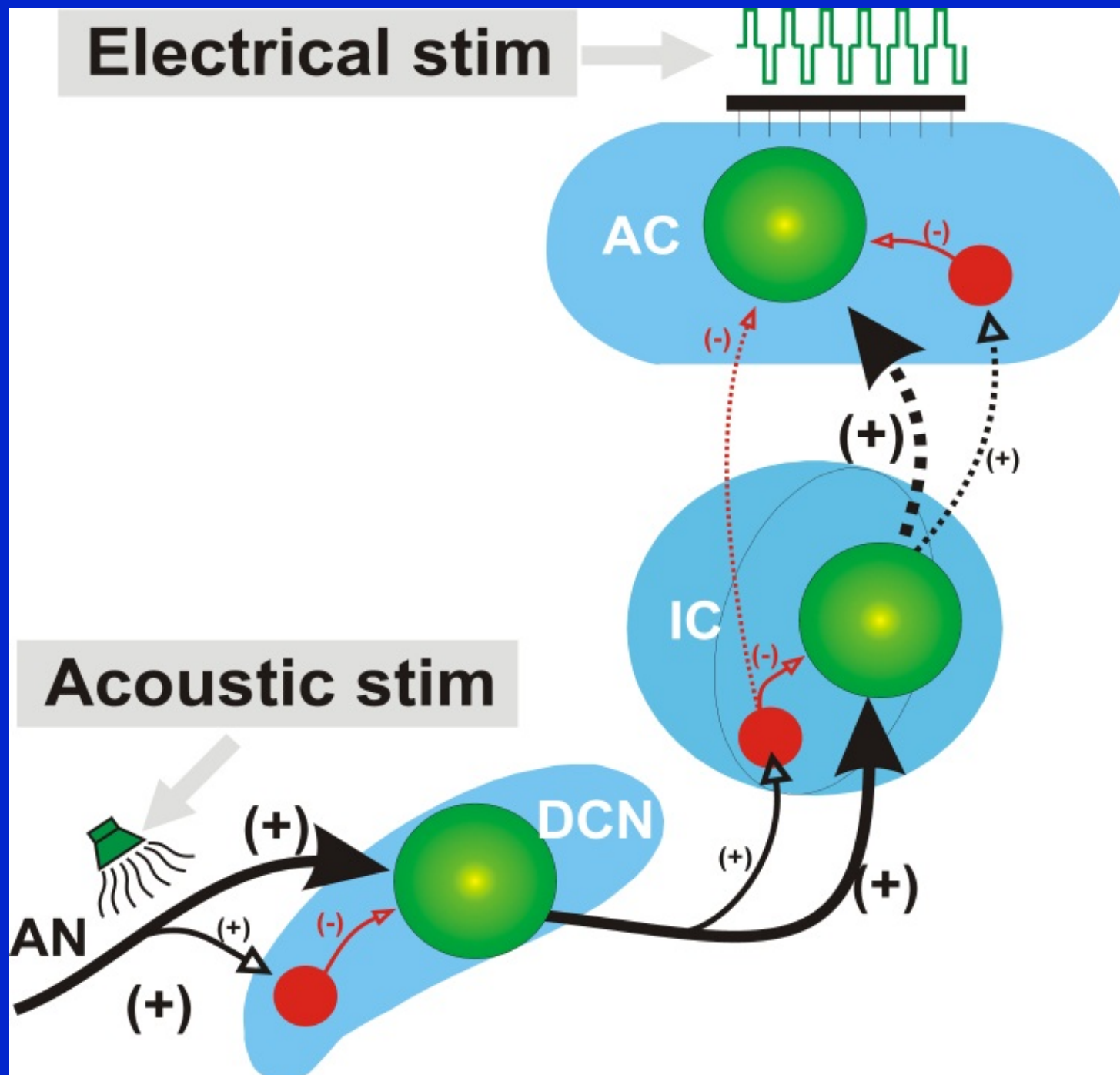

Clinical evidence

Repetitive Transcranial Magnetic Stim (rTMS)

Limitations:

- Nonspecific stimulation (larger than AC, 33-96 cm²) (Jalinous, 91)
- Limited penetration into brain tissue (Plewnia et al. 03)



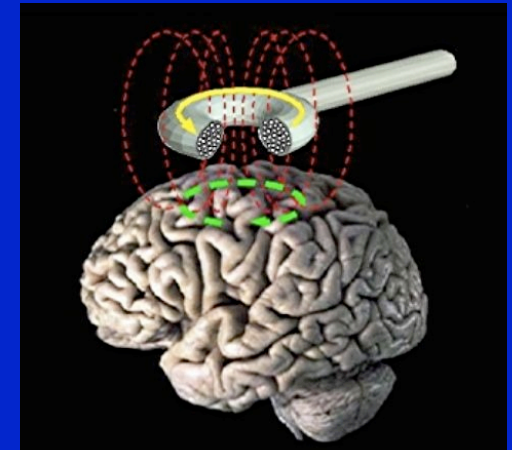

Auditory Cortex E-Stimulation (ACES)

Advantages & Limitations:

- Better suppression with focal stimulation
- Large variability

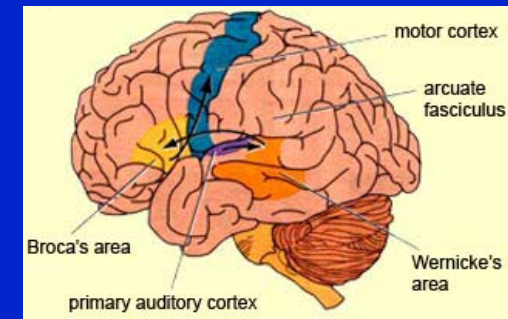

Transcranial Direct Current Stimulation (tDCS)

Vanneste et al., 2011

Acoustic (bottom-up) modulation (10-18 kHz, 50 dB SPL)

Kwong, Zhang (2010)



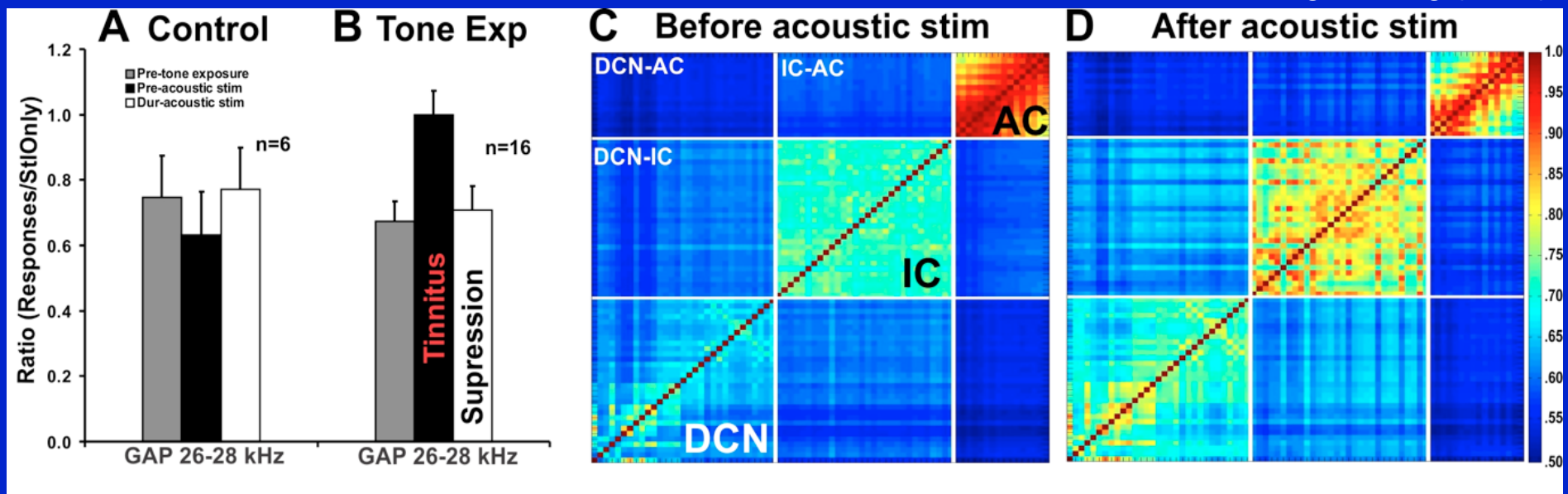

ACES (top-down) modulation



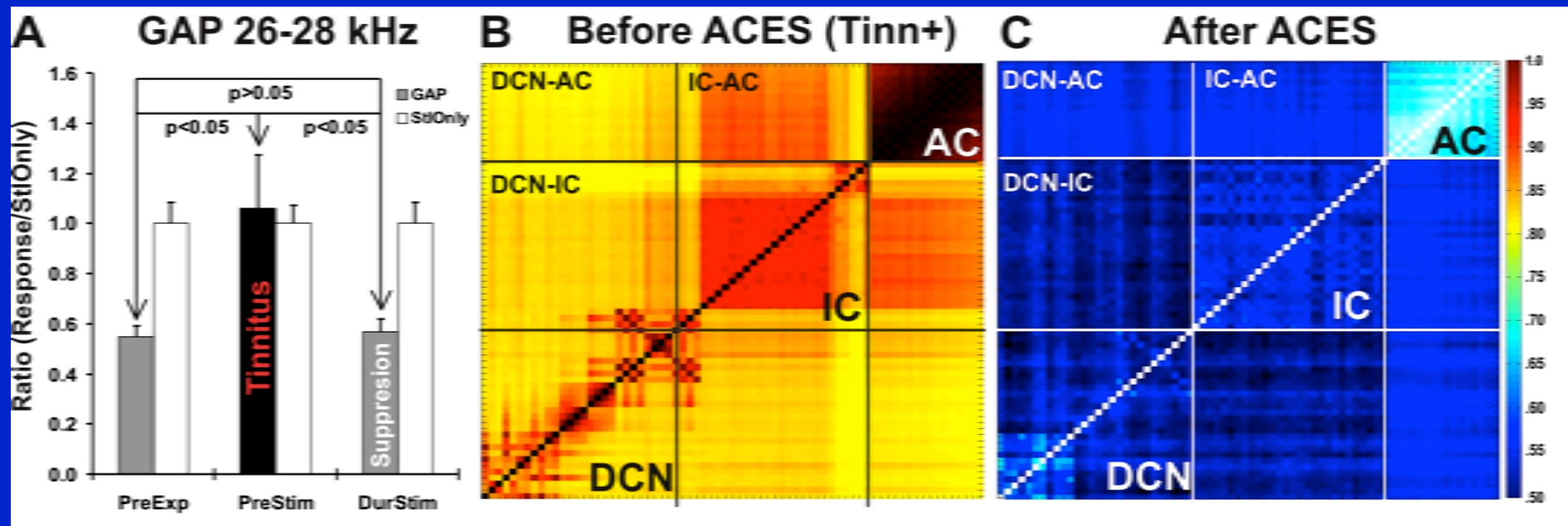

Zhang et al. JARO, 2011

THANK YOU